SACRUM - T8

Lateral view

Anterior view



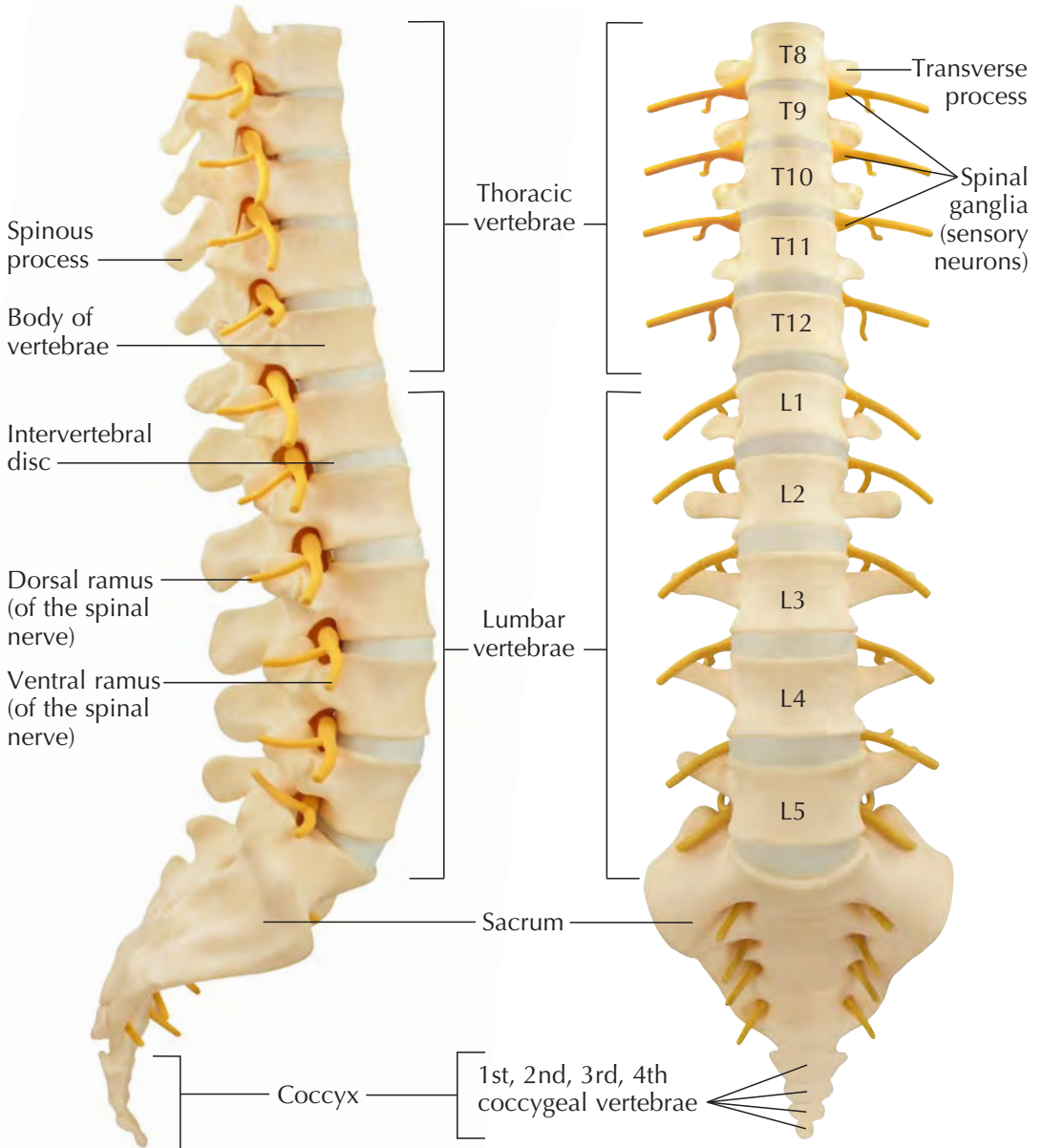

SACRUM - T8

**Sacrum
anterior
inferior view**



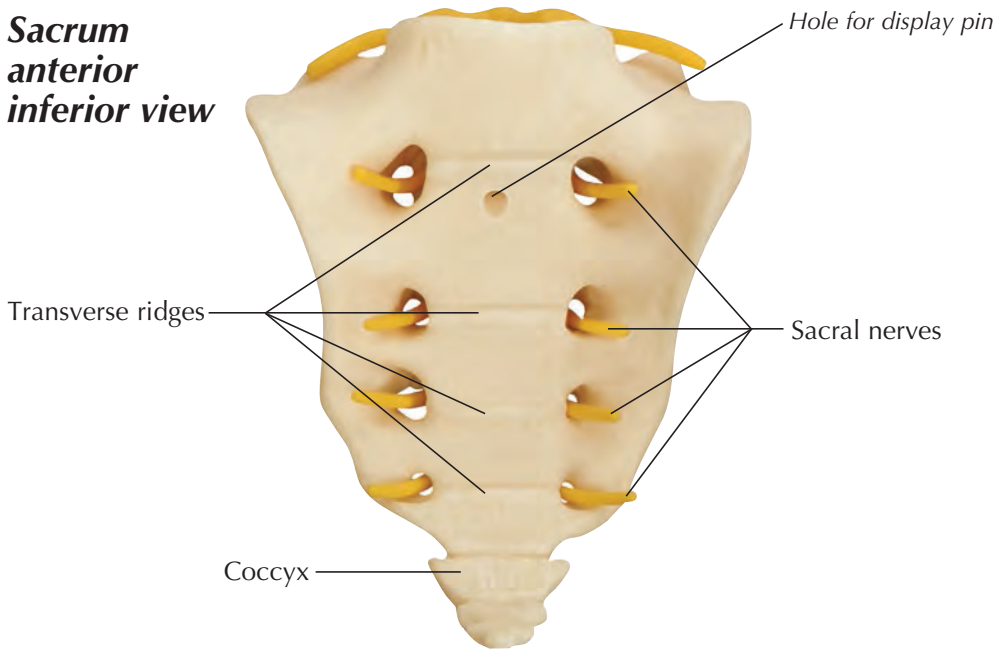

**Sacrum
posterior
superior view**

