CORNEA CONDITIONS

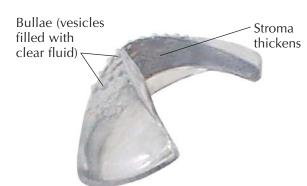

Bullous Keratopathy

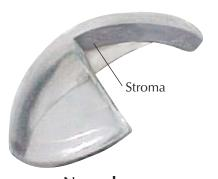

Normal



Fuch's Endothelial Dystrophy



Keratoconus

GPI ©2004

www.gpianatomicals.com

