## **CATARACTS**



**Mature cataract**Entire lens has become opaque.

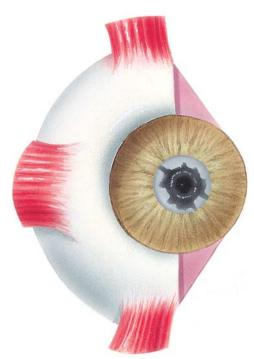

Capsular Pseudoexfoliation cataract

An opacity located in the outer portion of the lens.



Posterior Subcapsular cataract

A common cataract with vision particularly hampered by bright light.



## **Nuclear cataract**

The most common cataract. The lens nucleus becomes brown and eventually entire lens is affected.



**Cortical cataract** 

Spoke formation involving the lens cortex.

**GPI** ©1999

